# CT ANGIOGRAPHIC STUDY OF VARIATIONS OF HUMAN RENAL ARTERIES

Bhimsen Tyagi\*, Archana Sharma\*, G.L.Nigam\*, V.D.Pandey\* Arvind Yadav\*, Ketu Chauhan\*

\* Department of Anatomy LLRM Medical College, Meerut.

### ABSTRACT

The renal artery exhibits a wide spectrum of variations of origin. The renal artery anatomy plays a considerable role in selecting donors. 3-D angiotomography is the best modality for vascular anatomic evaluation. Understanding the position and length of the accessory renal arteries, are advantageous to make use of selective arteriography, arterial embolism therapy and plan stent grafts. Aim of the present study is to determine the variation of accessory renal arteries regarding their number in western U.P population. The data was collected by using CT Scan machine (G.E Optima, 64 channel) with software singo. Sample size- CT angiogram of 50 males and 50 females were included in the study. Inclusion criteria-subjects who were free from renal pathology, Exclusion criteria- Subjects who have renal pathology. Present study reveals that Accessory Renal Artery present in 31% cases, Out of which 21% in males and 10% in females. Male dominance is seen in the prevalence of accessory renal arteries.

**KEY WORDS :** Accessory renal artery, Variation in origin, CT andiography.

### INTRODUCTION

A single renal artery to each kidney is present in approximately 70% of individuals. The arteries vary in their level of origin and in their calibre, obliquity and precise relations. In its extrarenal course each renal artery gives off one or more inferior suprarenal arteries, a branch to the ureter and branches which supply perinephric tissue, the renal capsule, and the pelvis. Near the renal hilum, each artery divides into an anterior and a posterior division, and these divide into segmental arteries supplying the renal vascular segments.(1)

Accessory renal arteries are common (30% of individuals), and usually arise from the aorta above or below (most commonly below) the main renal artery and follow it to the renal hilum. They are regarded as persistent embryonic lateral splanchnic arteries. Accessory vessels to the inferior pole cross anterior to the ureter and may, by obstructing the ureter, cause hydronephrosis. Rarely, accessory renal arteries arise from the coeliac or superior mesenteric arteries near the aortic bifurcation or from the common iliac arteries. (1)

### **MATERIAL AND METHODS**

Aim of the present study is to determine the variations of renal vasculature regarding their number and vertebral level of origin in western U.P population. The data was collected by using CT Scan machine( G.E Optima, 64 channel) with software singo. angiographic data of 100 patients was collected.

**Sample size-** Ct angiograms of 50 male and 50 female subjects were included in the study.

**Inclusion criteria-** Subjects who were free of any signs & symptoms related to kidney pathology

**Exclusion criteria-** Subjects who have Hydronephrosis, Renal calculi, Arterial pathology such as aneurysm or tumours.

CT angiography was randomly selected from the records of patients who were referred for the scan during the period between June 2014 to June 2015 from *Dr. O. P. Gupta Imaging center, Meerut*.

To cover the whole abdominal aorta in each patient, spiral CT angiography scan was made and thin slices (0.6 mm) axial images were obtained.

Both sagittal and coronal images were reconstructed. 3-D reconstruction was done from the data gained by the spiral CT examination.

Address for Correspondence : Dr. Bhimsen Tyagi (JR-III) Department of Anatomy LLRM Medical College, Meerut. Bhimsen Tyagi, Archana Sharma, G.L.Nigam, V.D.Pandey Arvind Yadav, Ketu Chauhan

Manipulation of the 3-D images was done by rotation to get the correct planes and deletion of unnecessary anatomical details to clarify the renal artery away from superimposed structures.

Data were saved to a portable hard disk. The 3-D CT angiography results were analyzed to note the presence of an extra renal artery.

The length of accessory renal artery are electronically measured from origin to termination.(Figure)

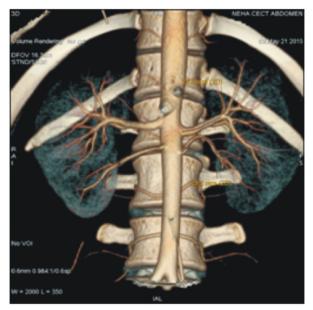

Fig.1:Length of Left accessory renal artery.

### **OBSERVATIONS**

Accessory renal arteries are present in 31% of cases, Out of which 5% ARAs present on the Rt side, 20% ARAs present on the left side, and 6% bilaterally (Fig. 1 and Fig.2).

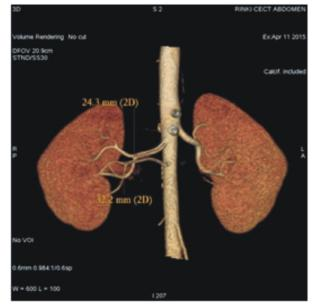

Fig.2: Length of right accessory renal artery.

| Right ARA | Left ARA | B/L ARA |
|-----------|----------|---------|
| 5%        | 20%      | 6%      |

 Table. 1. Percentage of frequency of Accessory renal arteries

21% accessory renal arteries are present in males and 10% in females.

|        | RIGHT | LEFT | B/L |
|--------|-------|------|-----|
| MALE   | 3%    | 14%  | 4%  |
| FEMALE | 2%    | 6%   | 2%  |

**Table. 2** Percentage of frequency of Accessory

 renal arteries in males and females.

|  | SEX    | N  | Length (mm) Mean | Std. Deviation | Std. Error<br>Mean |
|--|--------|----|------------------|----------------|--------------------|
| Length of right accessory renal artery | Male   | 4  | 41.575           | 10.4123        | 5.2061             |
|  | Female | 7  | 39.329           | 11.7281        | 4.4328             |
| Length of left accessory renal artery  | Male   | 13 | 48.369           | 15.4489        | 4.2847             |
|  | Female | 13 | 12.1712          | 12.1712        | 3.3757             |

Table 3: Length of accessory renal artery.

| Author (year)                         | Population | Type of study         | Single(%) | Double (%) | Triple (%) |
|---------------------------------------|------------|-----------------------|-----------|------------|------------|
| Khamanarong et al (2004) <sup>3</sup> | Thai       | СТА                   | 82        | 17         | 1          |
| Ozkan et al (2006) <sup>4</sup>       | Turkish    | Conventional<br>Angio | 74        | 24         | 00         |
| Raman et al (2007)5                   | American   | 64 slice CTA          | 81        | 15.9       | 3.6        |
| Tarzmani et al (2008)6                | Iranian    | 64 slice CTA          | 74.4      | 22.6       | 2.1        |
| Saldarriaga et al (2008)7             | Colombian  | Cadaveric             | 74.9      | 25.1       | 00         |
| Ogeno et al (2010)8                   | Kenyan     | Cadaveric             | 71.8      | 24.8       | 2.6        |
| Anshu Mishra et al (2014)9            | Indian     | 64 slice CTA          | 83.02     | 15.09      | 1.89       |
| Present study                         | Indian     | 64 slice CTA          | 69        | 31         | 00         |

CT Angiographic Study Of Variations Of Human Renal Arteries

Table 4 : A comparative incidence of number of renal artery in different population-

#### DISCUSSION

A thorough knowledge of the variations of the renal artery is important with the increasing number of renal transplants. Accurate evaluation of donors in respect to their renal anatomy and its vasculature is an important part of donor screening which helps in planning surgery and avoiding surgery related complications(2). It is especially crucial for the laparoscopic harvest of kidney during which operative visibility and surgical exposure are limited, making details of vessel anatomy difficult to appreciate(2).

More than one renal artery (accessory renal artery) on either side was present in 32% subjects. Out of 106 renal arteries on right side 83.02% of kidneys were irrigated by single renal artery, 15.09% by two renal arteries and 1.89% by three renal arteries9.

Extra left (accessory) RA was found in 6 patients (4 male and 2 female), whereas, extra right RA was found in 8 patients (5 male and 3 female). Overall extra RA was found in 14% of all cases. It was situated at the level between lower L2 and lower L310.

Except for the main RA, the presence of extra RAs seems to be the most common anatomic variation of these arteries11, with an incidence ranging from 8.7% to 75.7%.6 The presence of an extra RA may exclude the donor or present a challenge for the transplanting surgeons12. Extra RA

was found in 14% of all cases in the present study. The RA diameter in kidneys with extra renal artery in the present study was significantly lower than those without an extra R.A. The presence of extra RAs is very probable when the main RA has a diameter of less than 0.42 cm. Kidneys presenting a main RA with diameter greater than 0.55 cm most probably do not present extra RA13.

A comparison of kidney side and accessory artery development revealed that an accessory artery occurred significantly more often on the right (32.47%) than on the left side (17.09%)6.

In our study we have find 31% (accessory renal artery) on either side. Out of 200 renal arteries, 69% of kidneys were irrigated by single renal artery, 31% by two renal arteries and we have not found any case of three renal arteries .In males, we have found 14% left side, 3% right side and 4% bilaterally while in females 2% Rt side, 6% in Lt and 2% bilaterally. Male dominance is seen in sexual dimorphism.

### CONCLUSION

Present study reveals that accessory renal artery present in 31 % Of the cases, in which 20% present in left side, 5% right side, 6% bilaterally.

In males, we have found 14% left side, 3% right side and 4% bilaterally while in females 2% Rt side, 6 % in Lt and 2% bilaterally. Male dominance is seen in sexual dimorphism. Such aspects are important when considering a surgical approach, trauma, interpreting diagnostic images and teaching renal vascularization. The present study adds to the significance and knowledge of surgical anatomy. Understanding the position, calibre, the range of lengths, and the metric relations of the ARAs, were advantageous to make use of selective arteriography, renal transplant, arterial embolism therapy and plan stent grafts.

## REFERENCES

- Standring S (Ed), Gray's anatomy, The anatomical basis of clinical practice 40th edition: Churchill Livingstone: Elsevier, 2008: 1231.
- Zhang, J., Hu, X., Yin, X., Huang, T., Ren, L. and Yin, H. The role of multi-detector row CT in evaluation of living renal donors. Chin J Organ Transplant (Chin), 2009,30: 419-421.
- Khamanarong, K., Prachaney, P., Utaravichien, A., Tong-Un, T. and Sripaoraya, K. 2004. Anatomy of renal arterial supply, Clin Anat, 17: 334-6. . Khamanarong, K., Prachaney, P., Utaravichien, A., Tong-Un, T. and Sripaoraya, K. Anatomy of renal arterial supply, Clin Anat, 2004,17: 334-6.
- Ozkan, U., Oguzkurt, L., Tercan, F., Kizilkiliç, O., Koç, Z. and Koca, N. 2006 Renal artery origins and variations: angiographing evaluation of 855 consecutive patients. Diagn Interv Radiol, 2006,12: 183-6.
- 5. Raman S.S. Pojchamarnwipath S.M. and Mvangsomboon K. Surgically relevant Normal and variant Renal Parenchymal and vascular Anatomy in Pre-operative 16-MDCT Evaluation of potential Laparoscopic Renal Donors. AJR, 2007, 188: 105–14.

- Tarzamni MK, Nezami N, Rashid RJ, Argani H, Hajealioghli P, Ghorashi S. Anatomical differences in the right and left renal arterial patterns. Folia Morphol, 2008, 67(2):104-10.
- Saldarriaga B. Pinto S.A. and Ballesteros L.E. Morphological expression of the renal artery. A direct Anatomical study in a Colombian half-caste population. Int J Morphol, 2008, 26: 31–38.
- Ogeno J.A. Masaki C.O. Sinkeet S.R. Muthoka J.M. and Murunga A.K. Variant anatomy of renal arteries in a Kenyan population. Ann Transplant, 2010, 15(1):40-45.
- 9. Mishra Anshu, Sharma P K, Manik Punita, Singh Ragini, Singh S K et., Variation in Number and Vertebral Level of Origin of Renal Artery in North Indian Population, J. Biol. Chem. Res., 2014, Vol 31(1): 182-191.
- Mohamed Atif A Said Ahmed, and Hamed A. Gobran., morphometric Study of the Renal Arteries in Saudi Population from Aseer Region Using 3-D MDCT Angiography, Scince and Nature, 2013, 2(2): 41-45.
- Satyapal, K.S., Haffejee, A.A., Singh, B., Ramsaroop, L., Robbs, J.V. and Kalideen, I.M..Additional renal arteries incidence and morphometry. Surg Radio Anat, 2001, 23: 33-8
- 12. Flechner SM. Renal transplantation. In Tanagho EA, McAninch JW (eds): Smith's General Urology.New York: McGraw-Hill 2007 :546.
- 13. Aytac SK, Yigit H, Sancak T. Correlation between the diameter of the main renal artery and the presence of an accessory renal artery. J. Ultrasound Med, 2003, 22:433-9.